

Corrigenda

WHO Classification of Tumours, 5th edition: Soft Tissue and Bone Tumours

Corrigenda updated: January 2022 (after 2nd print run)

Summary of corrections:

The WHO Classification of Tumours Editorial Board (p. iv)

Drs Gronchi and Messiou have been added to the list of WHO Classification of Tumours Editorial Board expert members:

Gronchi, Alessandro
Fondazione IRCCS Istituto Nazionale dei Tumori
Milan

Messiou, Christina
Royal Marsden Hospital
London

Updated online: October 2020

Updated in print: Yes (in 2nd print run), October 2020

WHO classification of soft tissue tumours: ICD-O coding (p. 2–3)

The following footnote has been added at the end of the WHO classification (ICD-O coding) table:

Subtype labels are indented.

And several ICD-O labels have been corrected as shown below.

Original text	Corrected text
Fibroblastic and myofibroblastic tumours ... 9160/0 Angiofibroma NOS	Fibroblastic and myofibroblastic tumours ... 9160/0 Angiofibroma
So-called fibrohistiocytic tumours ... 9251/1 Giant cell tumour of soft parts NOS	So-called fibrohistiocytic tumours ... 9251/1 Giant cell tumour of soft parts
Peripheral nerve sheath tumours ... 9540/3 Melanotic malignant peripheral nerve sheath tumour	Peripheral nerve sheath tumours ... 9540/3 Malignant melanotic nerve sheath tumour

Updated online: October 2020

Updated in print: Yes (in 2nd print run), October 2020

Myositis ossificans and fibro-osseous pseudotumour of digits (p. 54)

Text that had accidentally been deleted from this page during the layout process for print has been added back to this section.

A corrected, printable version of page 54 is included at the end of the PDF version of this corrigenda document (<https://publications.iarc.fr/588>).

Original text	Corrected text
<p>is extraskeletal osteosarcoma, which lacks zonation and shows malignant cytology.</p> <p>Cytology Cytology features ...</p>	<p>Etiology Unknown</p> <p>Pathogenesis Most cases of myositis ossificans and FP harbour the fusion <i>COL1A1-USP6</i> (2980,3008,1036,260,1504). <i>USP6</i> fusion genes are also encountered in aneurysmal bone cyst and nodular fasciitis, tumours with overlapping morphology.</p> <p>Macroscopic appearance Myositis ossificans is well delineated and ovoid, has a glistening soft-tan haemorrhagic centre and a firm greyish-white gritty periphery, and is 2–12 cm (average: 5 cm). FP is tan/grey/pink, smaller, and less well demarcated.</p> <p>Histopathology Myositis ossificans is characterized by zonal architecture. Initially, it is densely cellular, composed of spindle cells oriented randomly or in short intersecting fascicles. The spindle cells have eosinophilic cytoplasm and plump vesicular nuclei with nucleoli. Normal mitoses are often numerous. The stroma is vascular and myxoid and contains fibrin, extravasated erythrocytes, scattered lymphocytes, and osteoclast-like giant cells. Blood-filled cysts may be present. Peripherally, the spindle cells merge with osteoblasts that rim and populate ill-defined trabeculae and sheets of unmineralized woven bone, which is surrounded by well-formed trabecular and cortical-type bone that remodels into lamellar bone. Occasionally, the matrix contains cellular hyaline cartilage or the zonal architecture is not well developed (12,802,2116,2335,2658,2987). The bone is randomly distributed in FP. An important differential diagnosis is extraskeletal osteosarcoma, which lacks zonation and shows malignant cytology.</p> <p>Cytology Cytology features ...</p>

Updated online: n/a – This error was present in the print version only

Updated in print: Yes (in 2nd print run), October 2020

Angiofibroma of soft tissue (p. 82)

The ICD-O label has been corrected as shown.

Original text	Corrected text
ICD-O coding 9160/0 Angiofibroma NOS	ICD-O coding 9160/0 Angiofibroma

Updated online: October 2020

Updated in print: Yes (in 2nd print run), October 2020

Giant cell tumour of soft tissue (p. 141)

The ICD-O label has been corrected as shown.

Original text	Corrected text
ICD-O coding 9251/1 Giant cell tumour of soft parts NOS	ICD-O coding 9251/1 Giant cell tumour of soft parts

Updated online: October 2020

Updated in print: Yes (in 2nd print run), October 2020

Arteriovenous malformation/haemangioma (p. 147)

Some of the content has been moved from the *Definition* subsection to later in the section as shown below.

Original text	Corrected text
Definition Arteriovenous malformation/haemangioma (AVM/H) is a fast-flow, mostly congenital vascular anomaly characterized by the presence of arteriovenous shunts. There are two distinctive forms: deep-seated and cutaneous (cirroid aneurysm or acral arteriovenous tumour). Most cases of extracranial AVM/H harbour MAP2K1 mutations, resulting in upregulated MAP2K1 (MEK1) activity. When these lesions involve multiple tissue planes, they are termed angiomatosis.	Definition Arteriovenous malformation/haemangioma (AVM/H) is a fast-flow, mostly congenital vascular anomaly characterized by the presence of arteriovenous shunts.
Subtype(s) None	Subtype(s) Deep-seated AVM/H; cutaneous AVM/H (also called cirroid aneurysm or acral arteriovenous tumour); angiomatosis (involving multiple tissue planes)
Etiology Unknown	Etiology Most are solitary and sporadic. Inherited lesions occurring as part of the rare capillary malformation–AVM syndrome are associated with germline RASA1 mutations, which are probably causative (3064A).

Original text	Corrected text
Pathogenesis Unknown	Pathogenesis Most cases of extracranial AVM/H harbour <i>MAP2K1</i> mutations, resulting in upregulated <i>MAP2K1</i> (<i>MEK1</i>) activity.
Reference cited above: 3064A. Thiex R, Mulliken JB, Revencu N, et al. A novel association between RASA1 mutations and spinal arteriovenous anomalies. <i>AJNR Am J Neuroradiol.</i> 2010 Apr;31(4):775–9. PMID: {20007727}	

Updated online: October 2020

Updated in print: Yes (in 2nd print run), October 2020

Pseudomyogenic haemangioendothelioma (p. 169)

The text has been corrected as shown.

Original text	Corrected text
Related terminology <i>Acceptable:</i> epithelioid sarcoma–like haemangioendothelioma.	Related terminology <i>Not recommended:</i> epithelioid sarcoma–like haemangioendothelioma.

Updated online: October 2020

Updated in print: Yes (in 2nd print run), October 2020

Embryonal rhabdomyosarcoma (p. 201)

The text has been corrected as shown.

Original text	Corrected text
Subtype(s) Embryonal rhabdomyosarcoma, <i>pleomorphic</i>	Subtype(s) Embryonal rhabdomyosarcoma, <i>anaplastic</i>

Updated online: October 2020

Updated in print: Yes (in 2nd print run), October 2020

Schwannoma (p. 226)

The text has been corrected as shown.

Original text	Corrected text
Related terminology <i>Acceptable:</i> neurilemmoma.	Related terminology <i>Not recommended:</i> neurilemmoma.

Updated online: October 2020

Updated in print: Yes (in 2nd print run), October 2020

Malignant peripheral nerve sheath tumour (p. 256)

In Table 1.04 (Table #5193 online), in the row for ANNUBP (atypical neurofibromatous neoplasm of uncertain biological potential), the proposed definition has been corrected as shown, in order to provide a lower limit as well as an upper limit.

Original text	Corrected text
ANNUBP: Proposed definition Schwann cell neoplasm with ≥ 2 of the following 4 features: cytological atypia, loss of neurofibroma architecture, hypercellularity, and < 1.5 mitoses/mm ² (< 3 mitotic figures per 10 HPFs ^a)	ANNUBP: Proposed definition Schwann cell neoplasm with ≥ 2 of the following 4 features: cytological atypia, loss of neurofibroma architecture, hypercellularity, and a mitotic count of > 0.2 mitoses/mm ² (> 1 mitotic figure per 50 HPFs ^a) and < 1.5 mitoses/mm ² (< 3 mitotic figures per 10 HPFs ^a)

Updated online: January 2022

Updated in print: No (pending next print run)

Malignant melanotic nerve sheath tumour (p. 258)

The ICD-O label has been corrected as shown.

Original text	Corrected text
ICD-O coding 9540/3 Melanotic malignant peripheral nerve sheath tumour	ICD-O coding 9540/3 Malignant melanotic nerve sheath tumour

Updated online: October 2020

Updated in print: Yes (in 2nd print run), October 2020

WHO classification of bone tumours: ICD-O coding (p. 338)

The following footnote has been added at the end of the WHO classification (ICD-O coding) table:

Subtype labels are indented.

And several ICD-O labels have been corrected as shown below.

Original text	Corrected text
Chondrogenic tumours ... 9220/1 Chondromatosis NOS	Chondrogenic tumours ... 9220/1 Synovial chondromatosis
Osteogenic tumours <i>Benign</i> 9180/0 Osteoma NOS 9191/0 Osteoid osteoma NOS	Osteogenic tumours <i>Benign</i> 9180/0 Osteoma 9191/0 Osteoid osteoma
Osteoclastic giant cell–rich tumours ... 9250/1 Giant cell tumour of bone NOS	Osteoclastic giant cell–rich tumours ... 9250/1 Giant cell tumour of bone

Original text	Corrected text
Notochordal tumours ... 9370/3 Chordoma NOS	Notochordal tumours ... 9370/3 Conventional chordoma
Other mesenchymal tumours of bone ... 8990/1 Mesenchymoma NOS	Other mesenchymal tumours of bone ... 8990/1 Fibrocartilaginous mesenchymoma

Updated online: October 2020

Updated in print: Yes (in 2nd print run), October 2020

WHO classification of bone tumours: ICD-O coding (p. 338)

Under the heading “Haematopoietic neoplasms of bone”, the following code has been added for Rosai–Dorfman disease.

Original text	Corrected text
Haematopoietic neoplasms of bone ... 9751/1 Langerhans cell histiocytosis NOS 9751/3 Langerhans cell histiocytosis, disseminated 9749/3 Erdheim–Chester disease Rosai–Dorfman disease	Haematopoietic neoplasms of bone ... 9751/1 Langerhans cell histiocytosis NOS 9751/3 Langerhans cell histiocytosis, disseminated 9749/3 Erdheim–Chester disease 9749/3 Rosai–Dorfman disease

Updated online: January 2022

Updated in print: No (pending next print run)

Synovial chondromatosis (p. 368)

The ICD-O label has been corrected as shown.

Original text	Corrected text
ICD-O coding 9220/1 Chondromatosis NOS	ICD-O coding 9220/1 Synovial chondromatosis

Updated online: October 2020

Updated in print: Yes (in 2nd print run), October 2020

Osteoma (p. 391)

The ICD-O label has been corrected as shown.

Original text	Corrected text
ICD-O coding 9180/0 Osteoma NOS	ICD-O coding 9180/0 Osteoma

Updated online: October 2020

Updated in print: Yes (in 2nd print run), October 2020

Osteoid osteoma (p. 394)

The ICD-O label has been corrected as shown.

Original text	Corrected text
ICD-O coding 9191/0 Osteoid osteoma NOS	ICD-O coding 9191/0 Osteoid osteoma

Updated online: October 2020

Updated in print: Yes (in 2nd print run), October 2020

Giant cell tumour of bone (p. 440)

The ICD-O label has been corrected as shown.

Original text	Corrected text
ICD-O coding 9250/1 Giant cell tumour of bone NOS	ICD-O coding 9250/1 Giant cell tumour of bone

Updated online: October 2020

Updated in print: Yes (in 2nd print run), October 2020

Conventional chordoma (p. 451)

The ICD-O label has been corrected as shown.

Original text	Corrected text
ICD-O coding 9370/3 Chordoma NOS	ICD-O coding 9370/3 Conventional chordoma

Updated online: October 2020

Updated in print: Yes (in 2nd print run), October 2020

Poorly differentiated chordoma (p. 456)

The ICD-O label has been corrected as shown.

Original text	Corrected text
ICD-O coding 9370/3 Chordoma NOS	ICD-O coding 9370/3 Poorly differentiated chordoma

Updated online: October 2020

Updated in print: Yes (in 2nd print run), October 2020

Fibrocartilaginous mesenchymoma (p. 470)

The ICD-O label has been corrected as shown.

Original text	Corrected text
ICD-O coding 8990/1 Mesenchymoma NOS	ICD-O coding 8990/1 Fibrocartilaginous mesenchymoma

Updated online: October 2020

Updated in print: Yes (in 2nd print run), October 2020

Rosai–Dorfman disease (p. 498)

The *ICD-O coding* subsection has been updated as shown.

Original text	Corrected text
ICD-O coding None	ICD-O coding 9749/3 Rosai–Dorfman disease

Updated online: January 2022

Updated in print: No (pending next print run)

References (p. 591)

A new reference has been added to the reference list:

3064A. Thiex R, Mulliken JB, Revencu N, et al. A novel association between RASA1 mutations and spinal arteriovenous anomalies. *AJNR Am J Neuroradiol.* 2010 Apr;31(4):775–9. PMID:20007727

Updated online: n/a – A standalone reference list is currently not included in WHO Classification of Tumours Online

Updated in print: Yes (in 2nd print run), October 2020

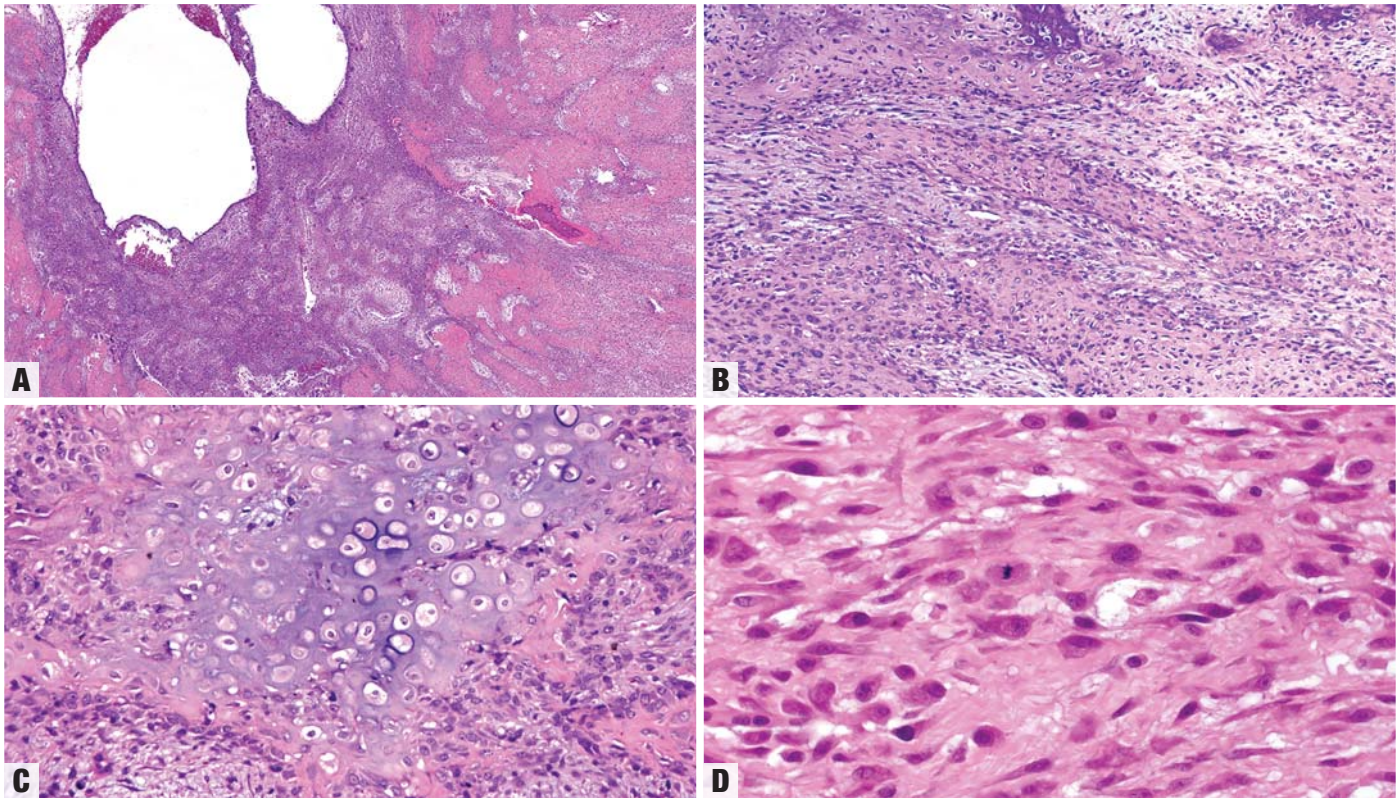

Fig. 1.58 Myositis ossificans. **A** Zonation pattern with focally cystic hypercellular centre surrounded by progressively maturing woven bone. **B** Poorly formed woven bone associated with osteoblasts merges with matrix that is well formed and trabecular in architecture. **C** Hypercellular hyaline cartilage undergoing enchondral ossification. **D** Fascicles of plump spindle cells with elongate nuclei that are mitotically active. The stroma is myxocollagenous with scattered extravasated red blood cells. Histological resemblance to nodular fasciitis is evident.

Etiology

Unknown

Pathogenesis

Most cases of myositis ossificans and FP harbour the fusion *COL1A1-USP6* {2980,3008,1036,260,1504}. *USP6* fusion genes are also encountered in aneurysmal bone cyst and nodular fasciitis, tumours with overlapping morphology.

Macroscopic appearance

Myositis ossificans is well delineated and ovoid, has a glistening soft-tan haemorrhagic centre and a firm greyish-white gritty periphery, and is 2–12 cm (average: 5 cm). FP is tan/grey/pink, smaller, and less well demarcated.

Histopathology

Myositis ossificans is characterized by zonal architecture. Initially, it is densely cellular, composed of spindle cells oriented randomly or in short intersecting fascicles. The spindle cells have eosinophilic cytoplasm and plump vesicular nuclei with nucleoli. Normal mitoses are often numerous. The stroma is vascular and myxoid and contains fibrin, extravasated erythrocytes, scattered lymphocytes, and osteoclast-like giant cells. Blood-filled cysts may be present. Peripherally, the spindle cells merge with osteoblasts that rim and populate ill-defined trabeculae and sheets of unmineralized woven bone, which is surrounded by well-formed trabecular and cortical-type bone

that remodels into lamellar bone. Occasionally, the matrix contains cellular hyaline cartilage or the zonal architecture is not well developed {12,802,2116,2335,2658,2987}. The bone is randomly distributed in FP. An important differential diagnosis is extraskeletal osteosarcoma, which lacks zonation and shows malignant cytology.

Cytology

Cytology features a dual cell population of spindle cells and large ganglion-like cells set in a myxoid stroma {1649}.

Diagnostic molecular pathology

Molecular studies for *USP6* rearrangement may be useful in the appropriate clinicopathological context.

Essential and desirable diagnostic criteria

Essential: hypercellular fascicles of uniform spindle cells; admixed woven bone with zonation, being most mature at the periphery.

Staging

Not clinically relevant

Prognosis and prediction

Treatment of myositis ossificans and FP is usually simple excision. Prognosis is excellent; recurrence is uncommon.